## **Colonoscopy Exam Images**



Patient:John SmithAttending Physician:William Fambord M.D.Patient ID:MRN-12345Referring Physician:Michael TrupnickExam Date:03/29/2010

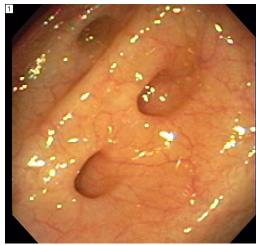

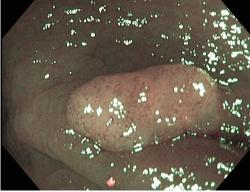

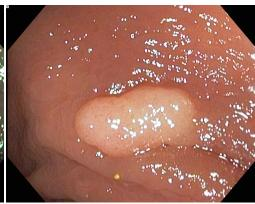

1 diverticulosis-colon-sigmoid colon

5 polyp(s)-colon-ileocecal valve

6 polyp(s)-colon-ileocecal valve

